

FIG. 1

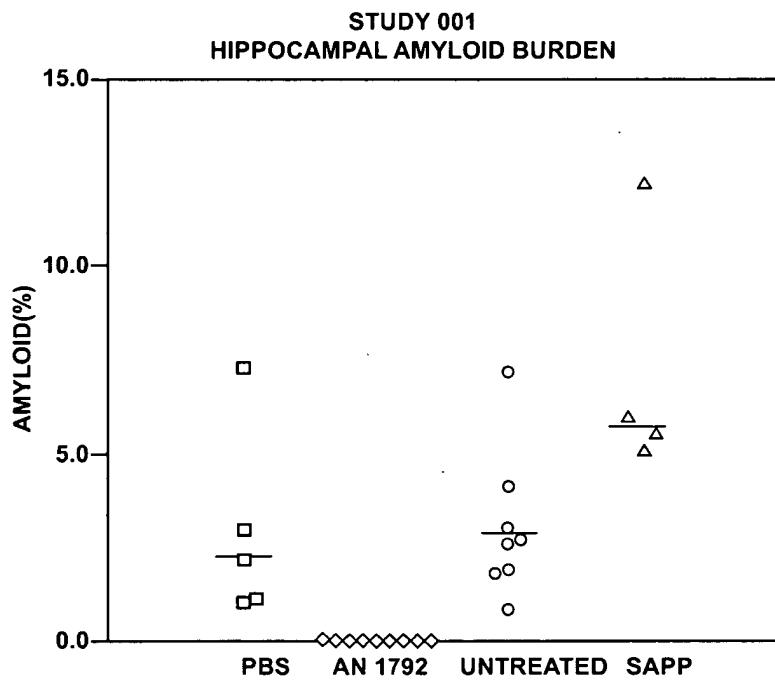

FIG. 2

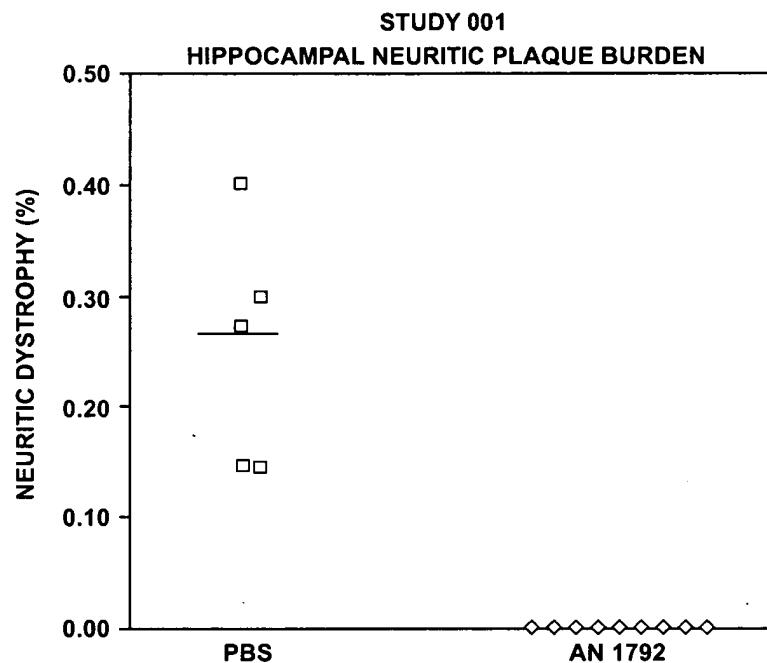

FIG. 3

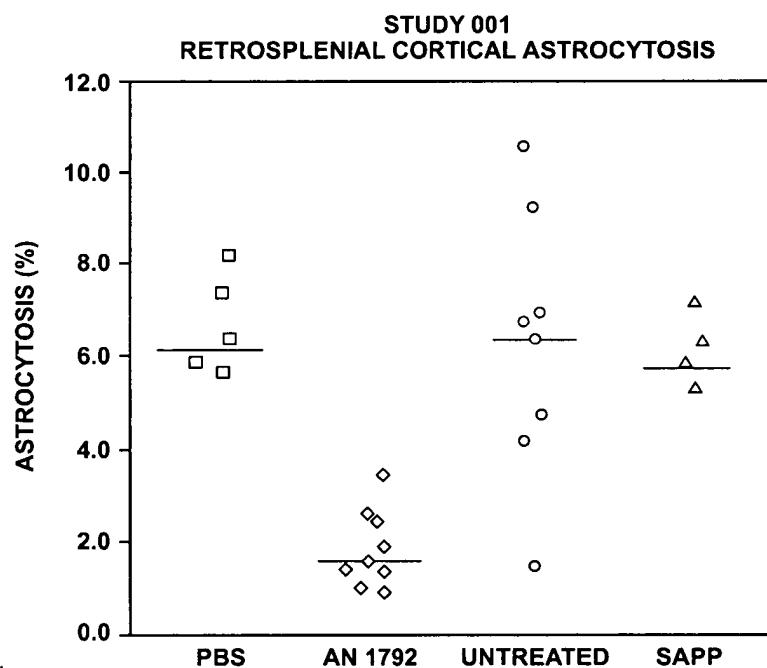

FIG. 4

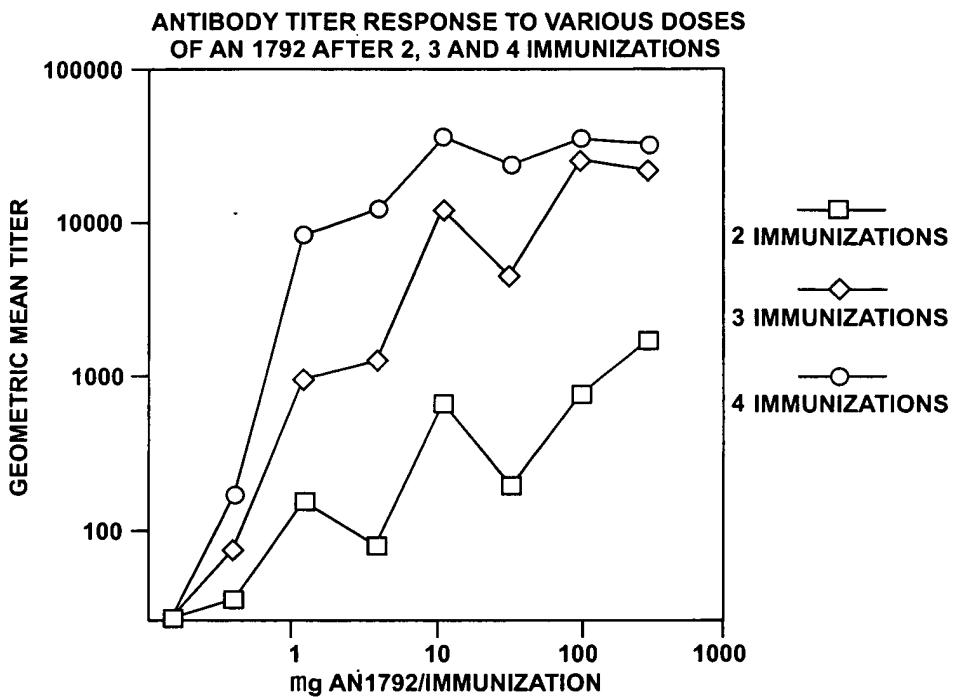

**FIG. 5**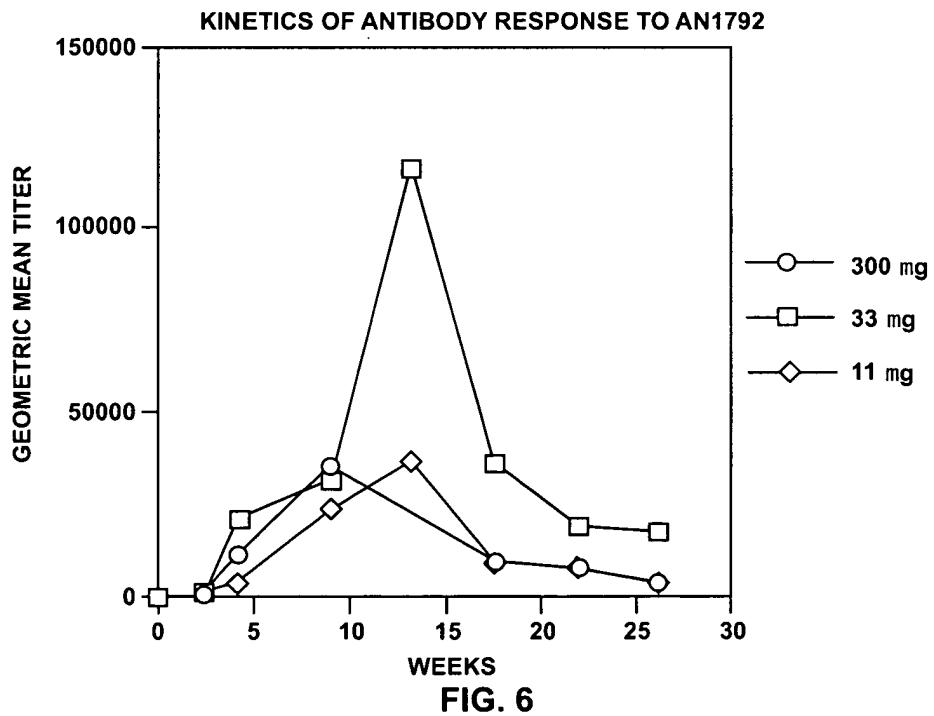 **FIG. 6**

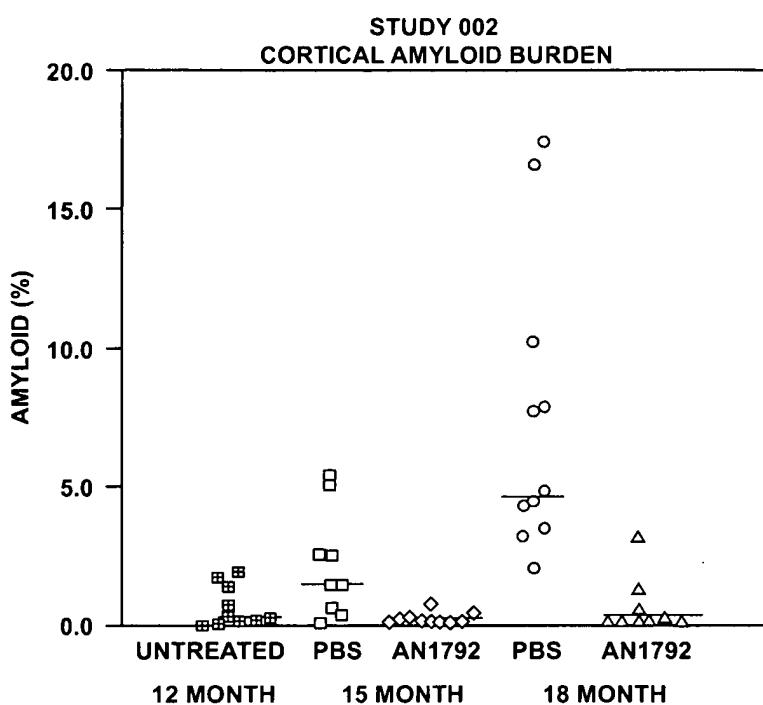

FIG. 7

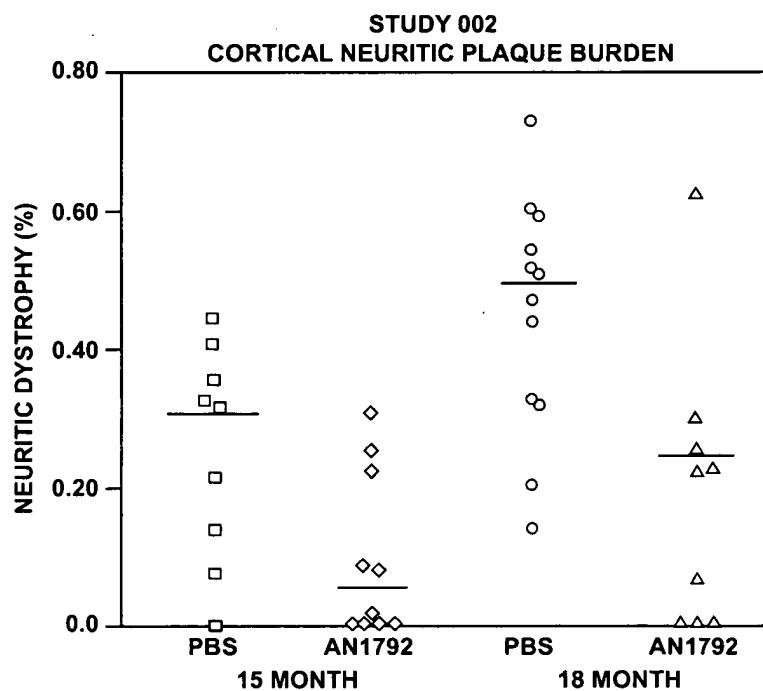

FIG. 8

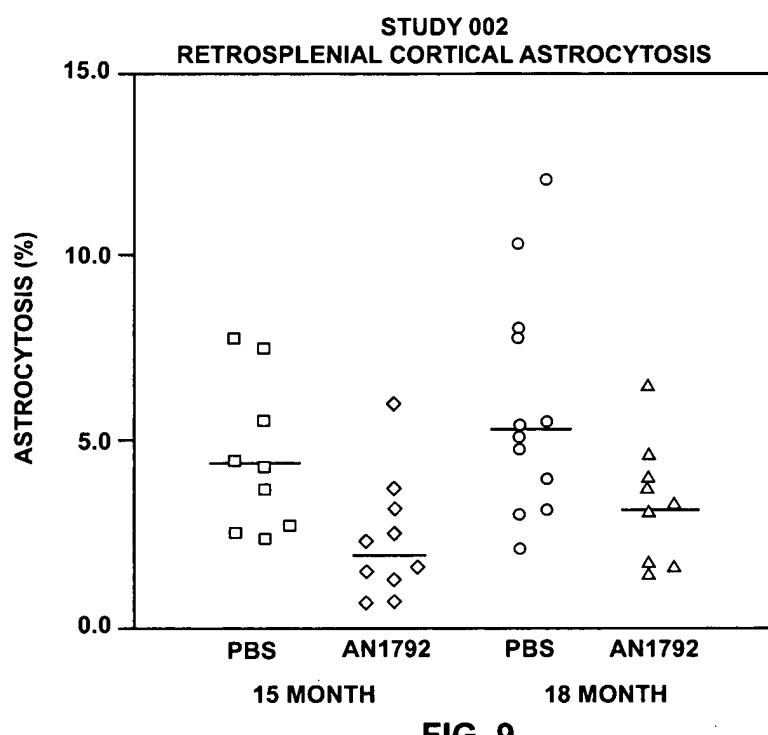

**FIG. 9**



STUDY 002
RETROSPLEINAL CORTICAL ASTROCYTOSIS

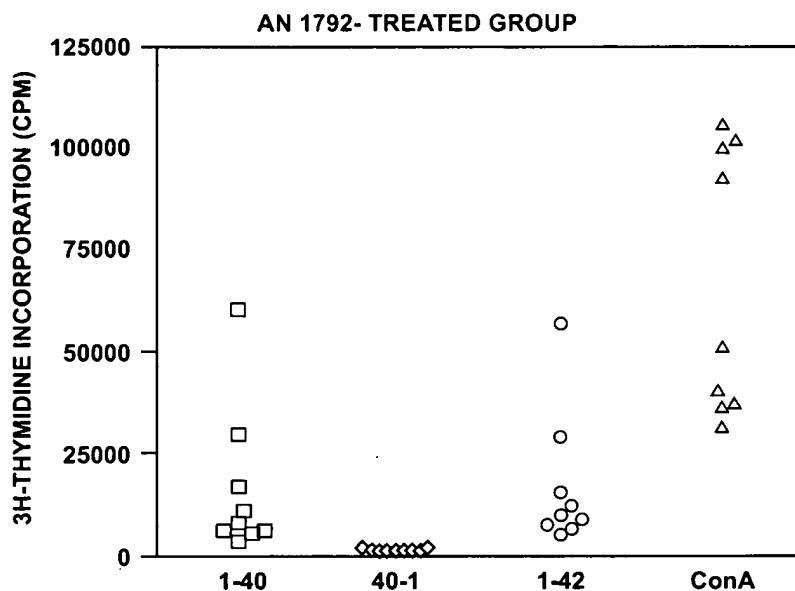

FIG. 10A

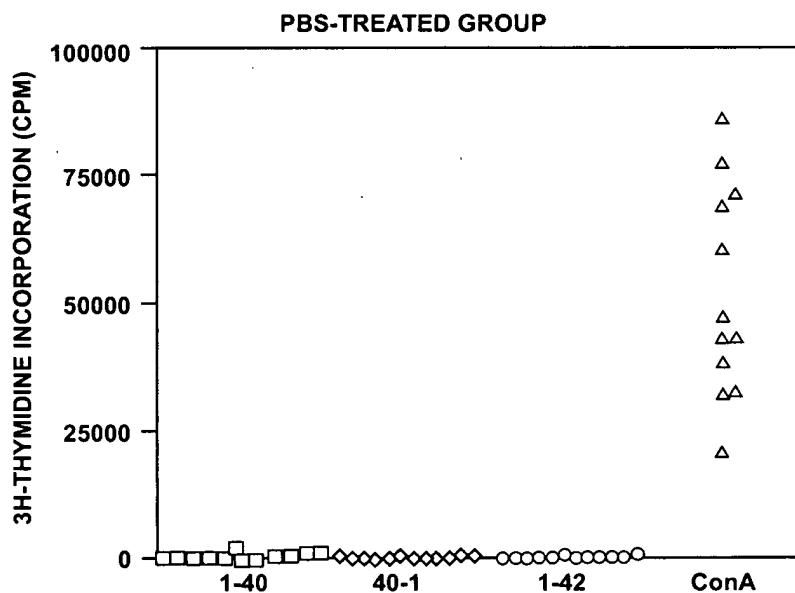

FIG. 10B


**STUDY 006
AB1-42-BINDING ANTIBODY TITERS**
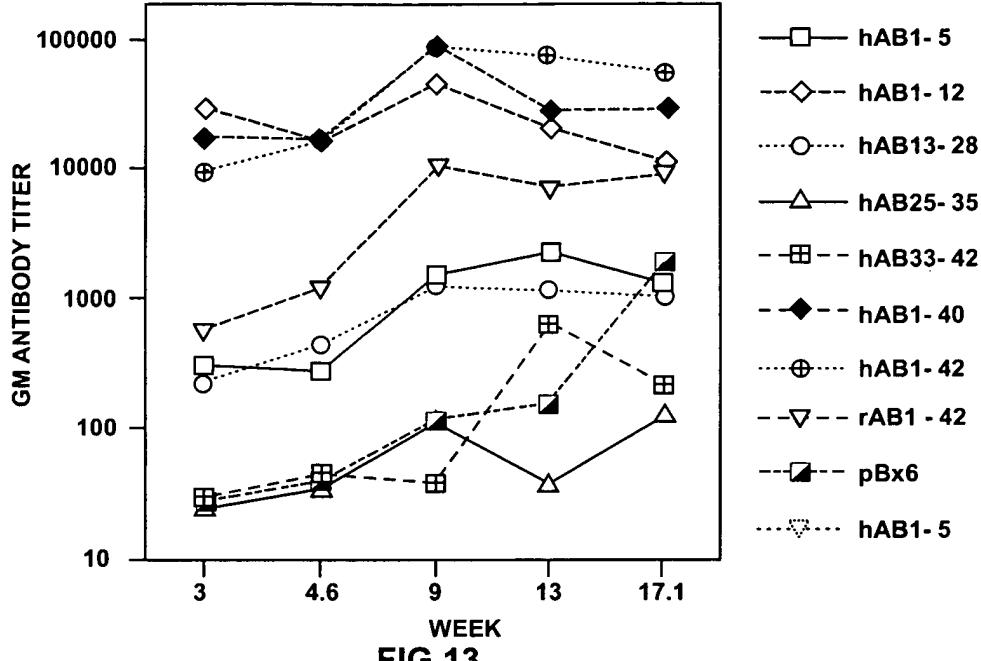

**FIG.13**
ANTIBODY RESPONSES TO AN 1792 WITH DIFFERENT ADJUVANTS
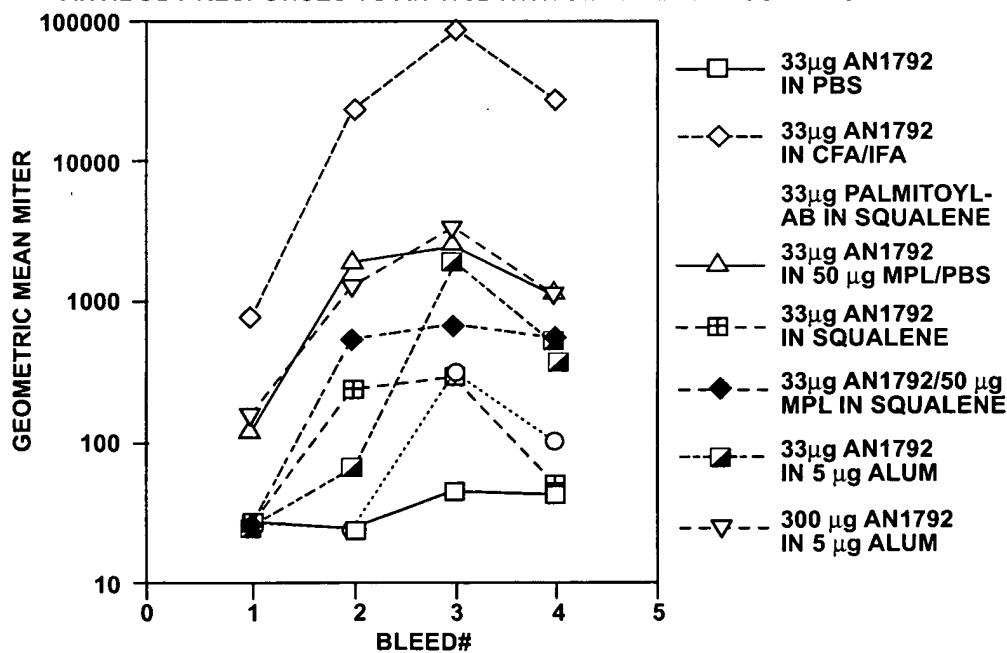

**FIG.14**



Replacement Sheet





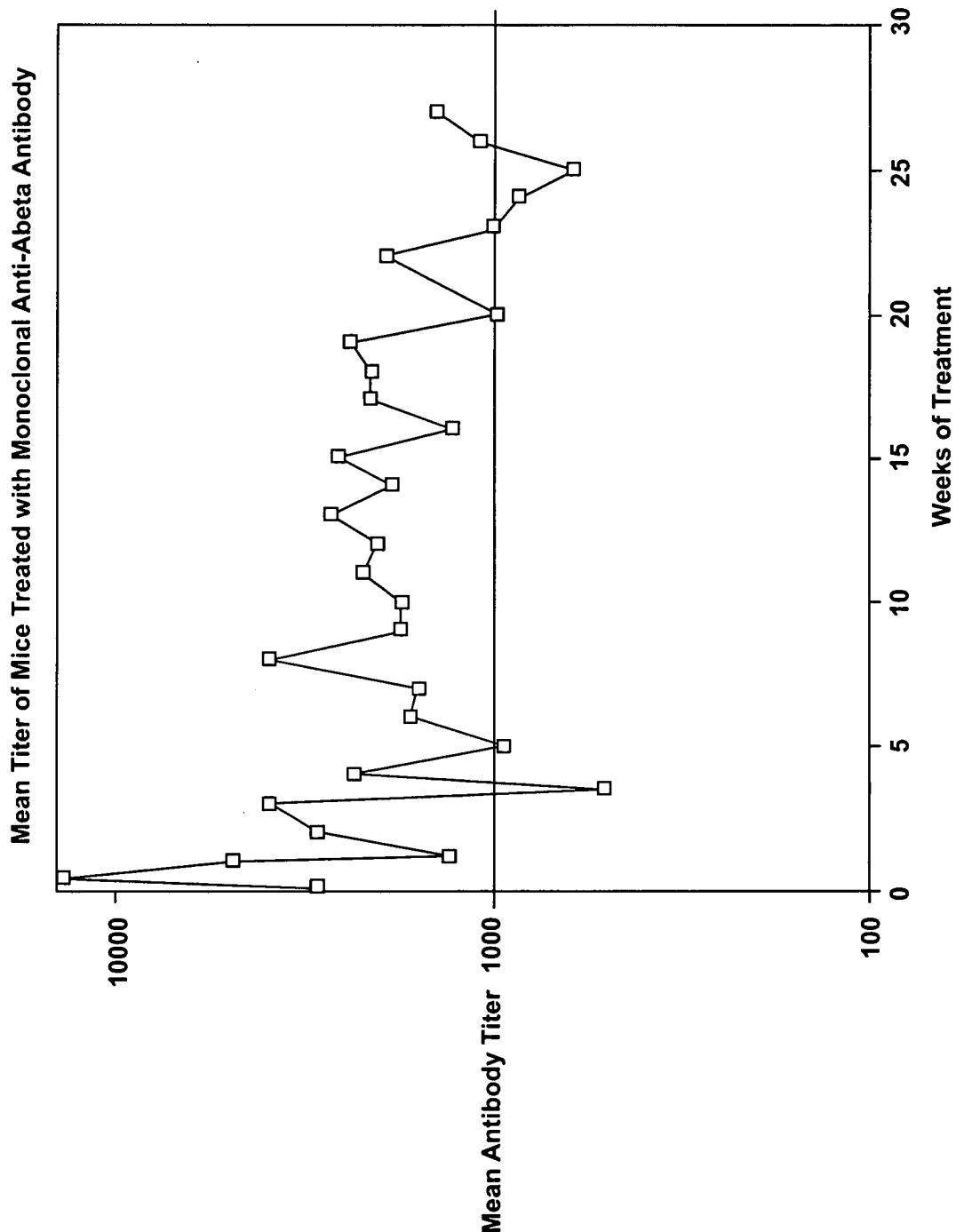

Mean Titer of Mice Treated with Monoclonal
21F12 Anti-Abeta Antibody

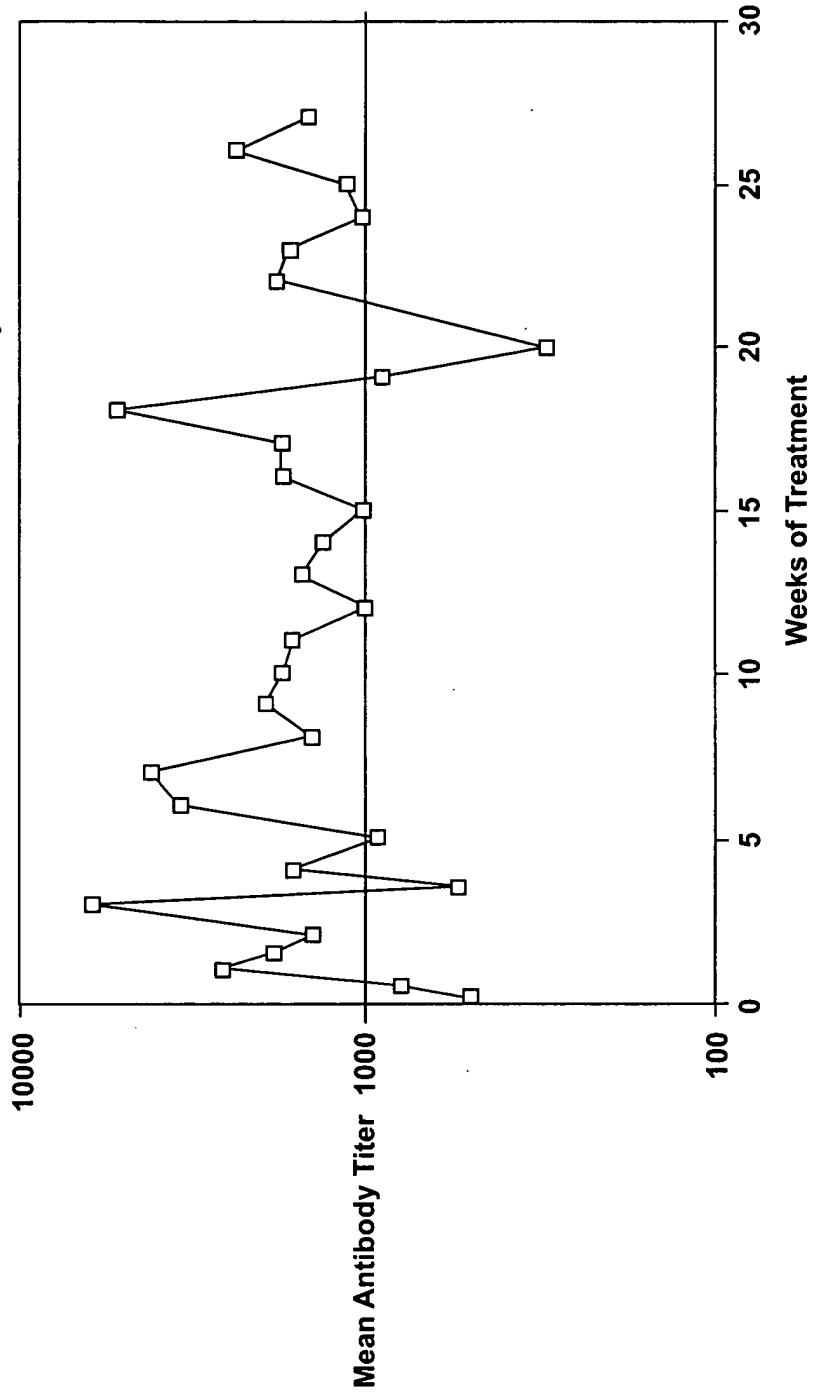

FIG. 18

Replacement Sheet

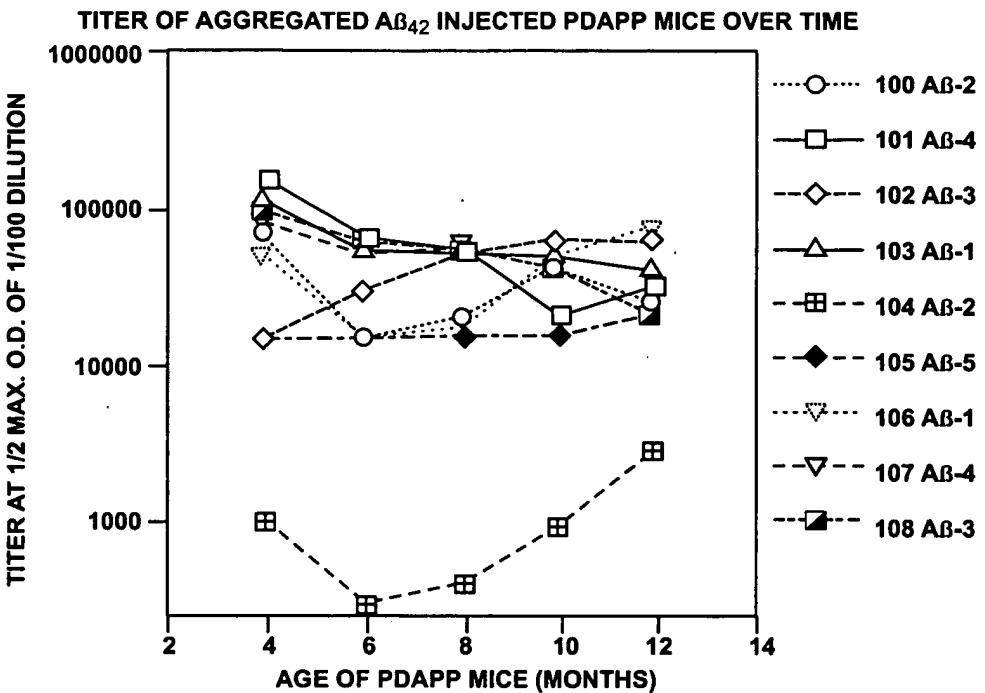

FIG. 1

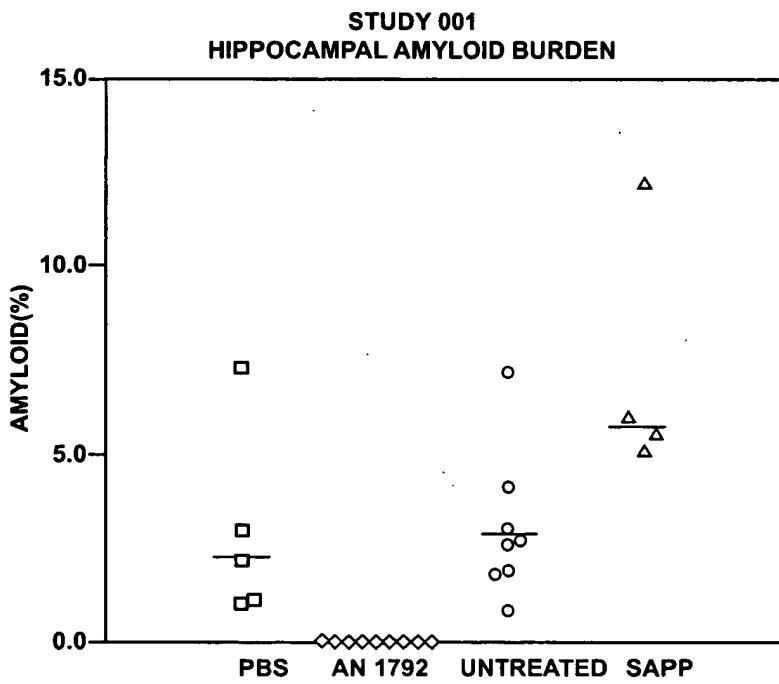

FIG. 2

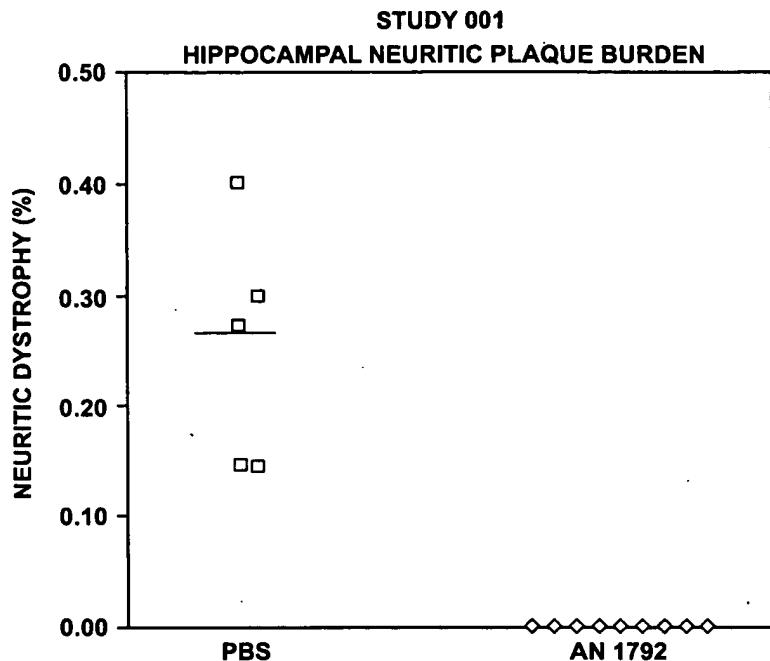

**FIG. 3**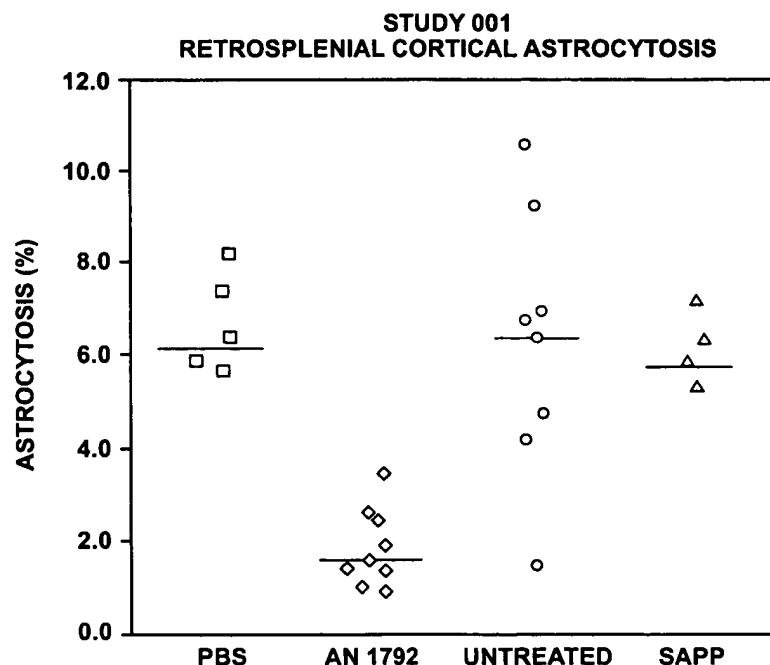 **FIG. 4**

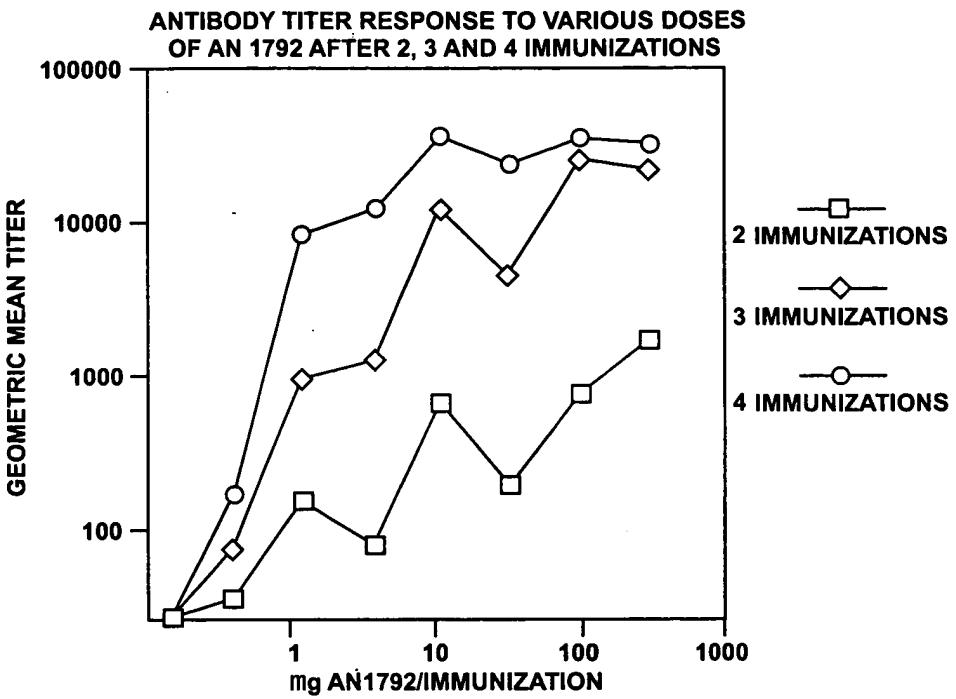

**FIG. 5**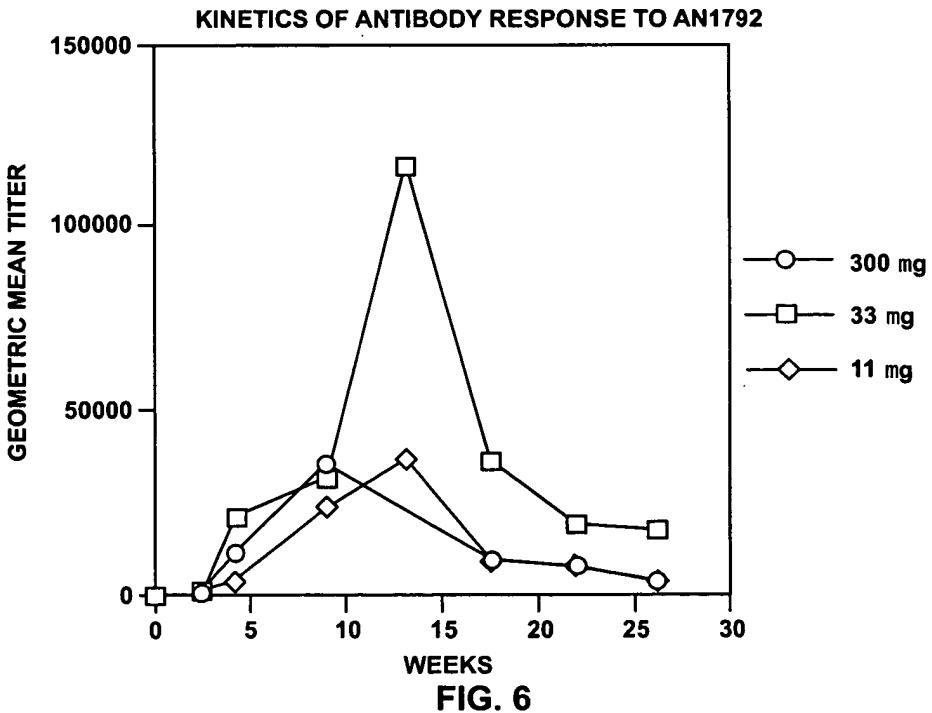 **FIG. 6**

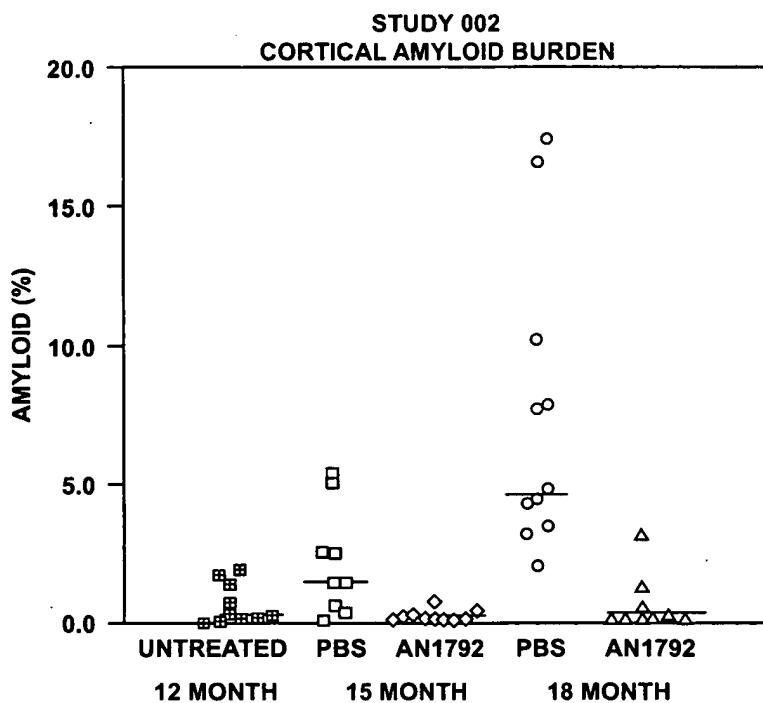

FIG. 7

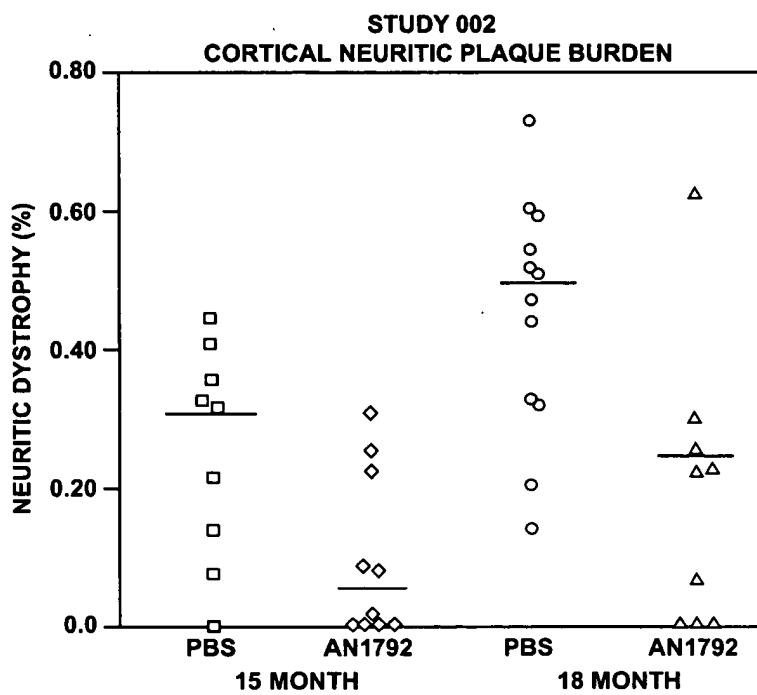

FIG. 8

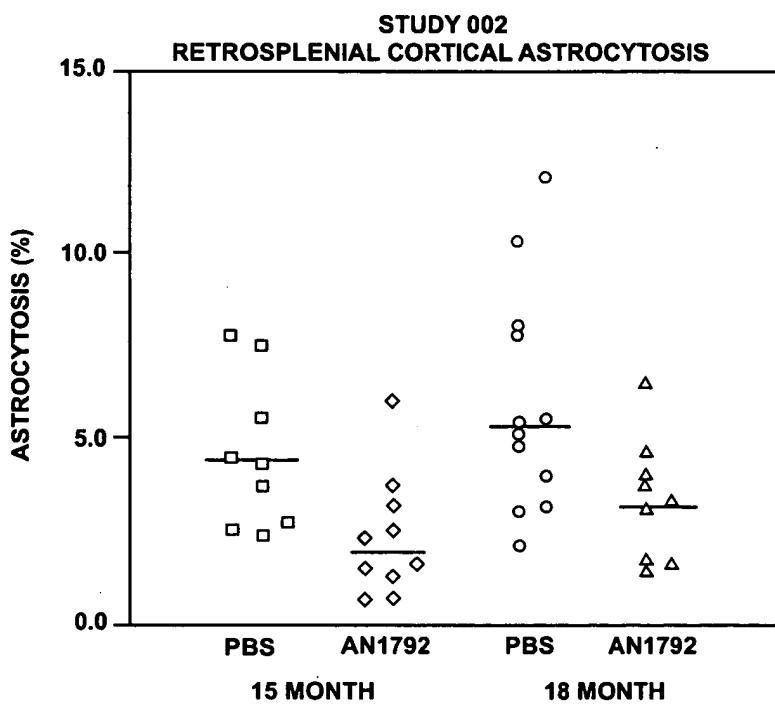

**FIG. 9**



STUDY 002
RETROSPLENIAL CORTICAL ASTROCYTOSIS

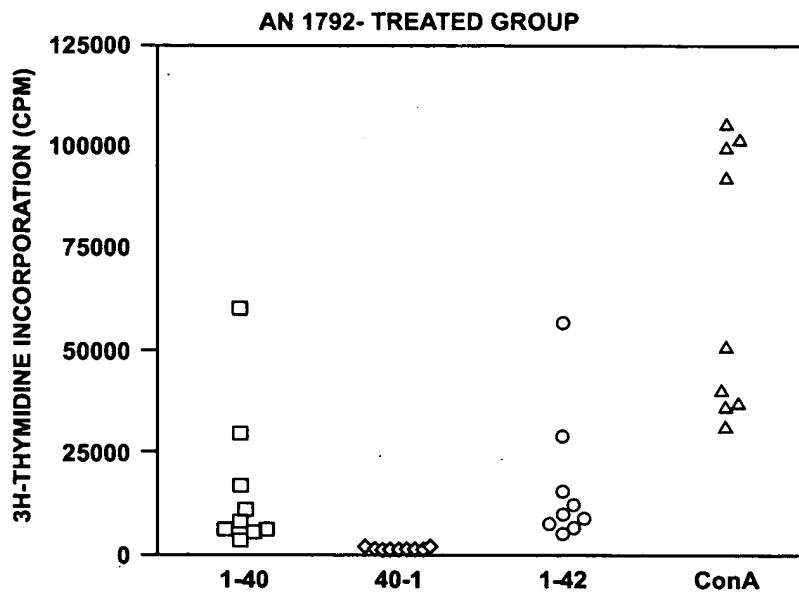

FIG. 10A

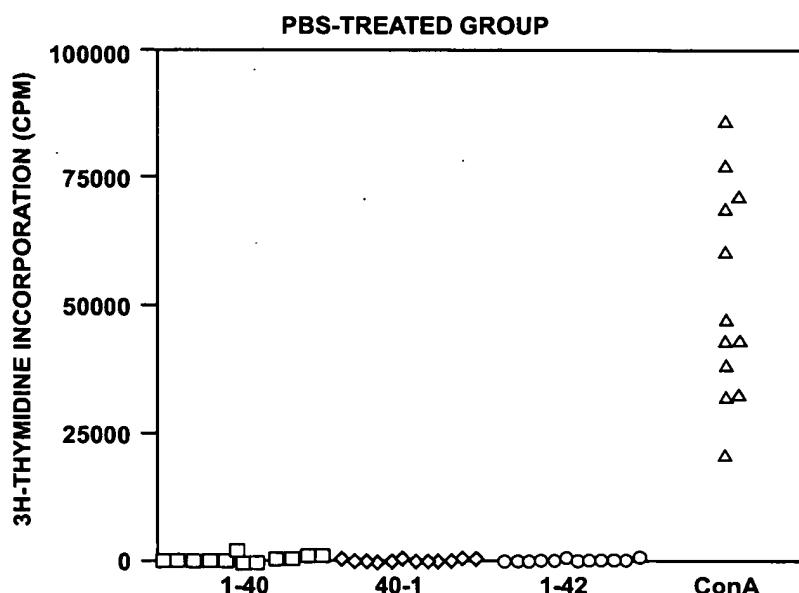

FIG. 10B

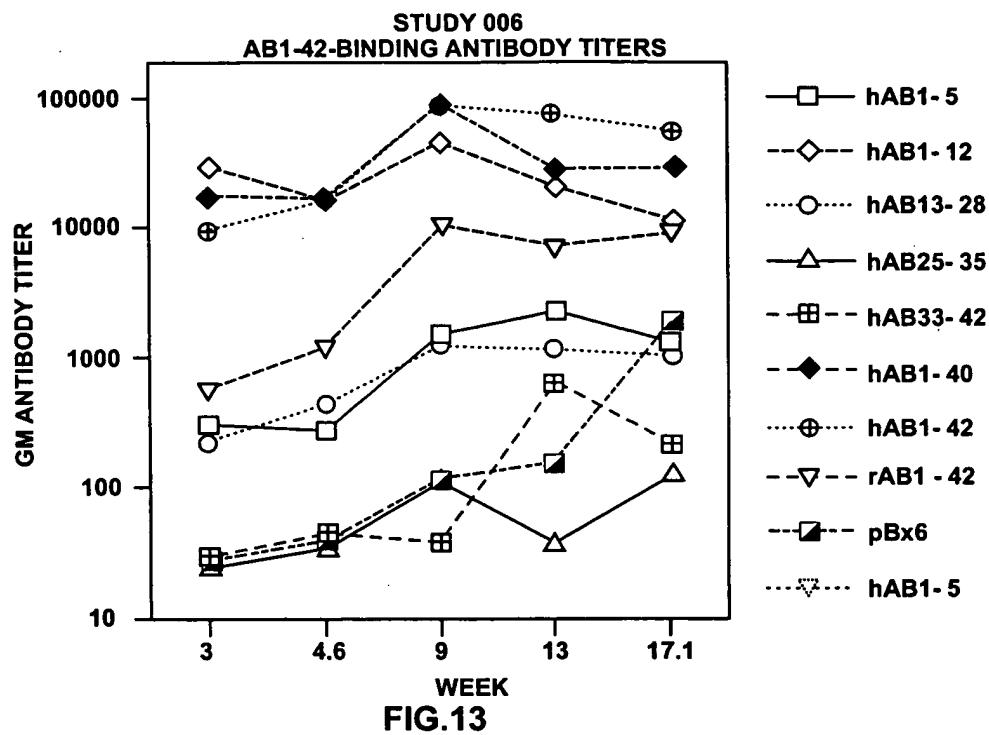

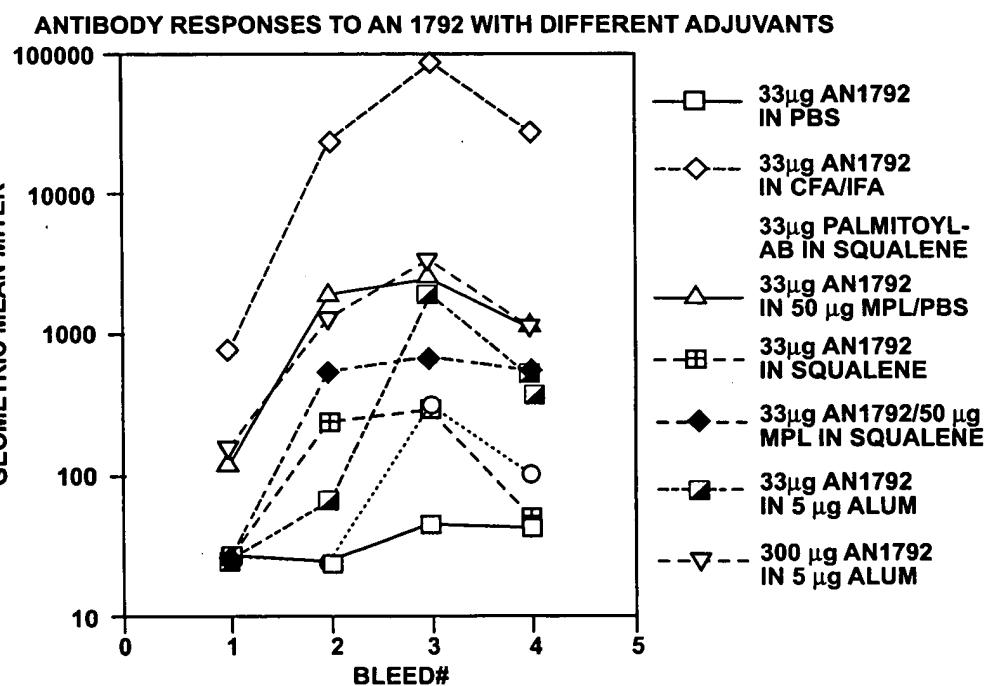

**FIG.14**



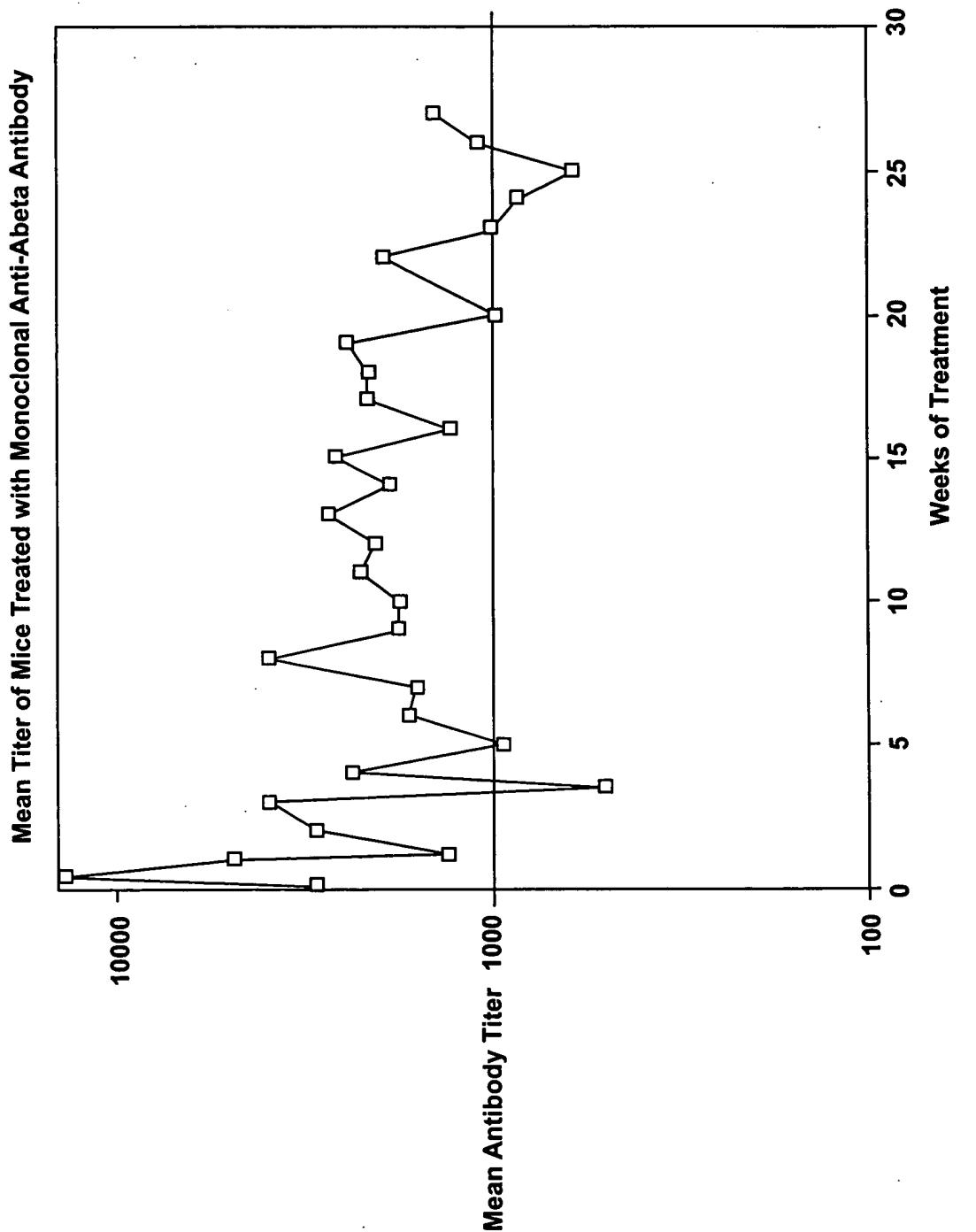

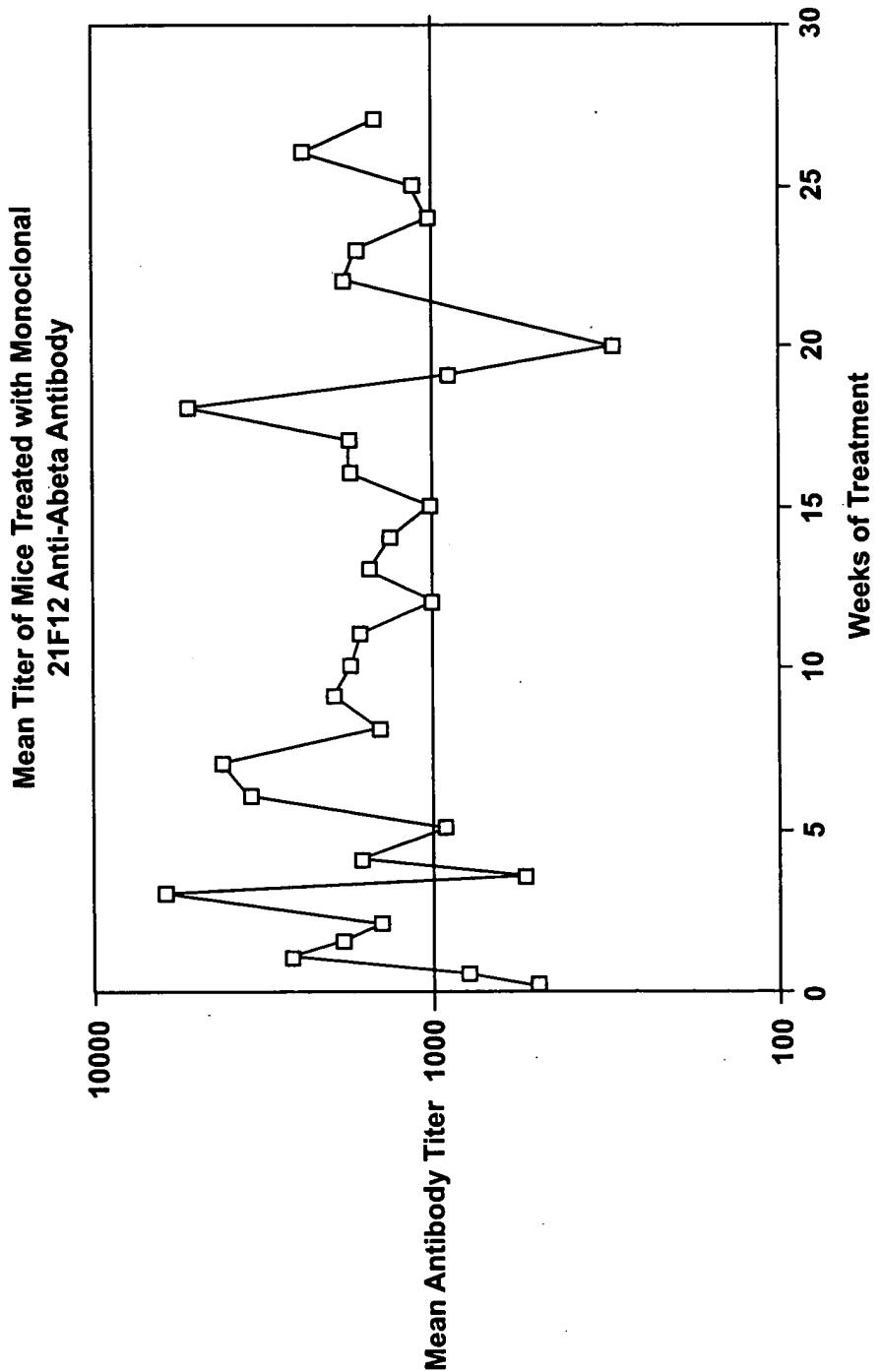

FIG. 18